Int. J. Trop. Vet. Biomed. Res. Vol. 3 (1) : 60-63; May 2018

www.jurnal.unsyiah.ac.id/IJTVBR E-ISSN: 2503-4715



Mammary Gland Tumor In Cat And Therapeutic Approach: A Case Report

Muhammad Hambal¹, Rizka Ayuni², Henni Vanda³ and Mustafa Sabri⁴

 ¹Faculty of Veterinary Medicine, Laboratory of Veterinary Parasitology, Syiah Kuala University, Darussalam-Banda Aceh, Indonesia
²Faculty of Veterinary Medicine, Laboratory of Veterinary Clinique, Syiah Kuala University, Darussalam-Banda Aceh, Indonesia
³Faculty of Veterinary Medicine, Laboratory of Veterinary Pharmacology, Syiah Kuala University, Darussalam-Banda Aceh, Indonesia
⁴Faculty of Veterinary Medicine, Laboratory of Veterinary Anatomy, Syiah Kuala University, Darussalam-Banda Aceh, Indonesia
⁴Faculty of Veterinary Medicine, Laboratory of Veterinary Anatomy, Syiah Kuala University, Darussalam-Banda Aceh, Indonesia
⁴Faculty of Ceterinary Medicine, Laboratory of Veterinary Anatomy, Syiah Kuala University, Darussalam-Banda Aceh, Indonesia

Abstract

This report describes a case of mammary gland tumor in a 1-year-old female cat using a mastectomy approach. The tumor was located on dexter side of mammae. Blood analysis showed good condition of the patient and ready for surgery. Mastectomy was conducted to remove the mass, and the tumor size was measured 7x5x4 cm with solid appearance. The cat was given antibiotics to prevent infection, and the wound dried in five days.

Keywords: Feline, Mammary tumor, Mastectomy, Therapeutic.

Background

Tumor or neoplasm is one of the most emerging issue in human and animal which need to be handled appropriately. The cause of this disease is varied and complex that difficult to handle. It does not show any clinical symptoms in early stage and require up (Soedjono, regular check 2009). Generally, mammary gland tumor is treated with chemotherapy to avoid invasive approach. Unfortunately, chemotherapy itself or in combination with herbal medicine still can not terminate the tumor cell growth. Therefore, mastectomy is the best treatment so far for mammary gland tumor.

Feline mammary gland tumor has been recorded as the most frequent diseases after haemopoetic and skin tumor. As many as 80 percents of mammary gland tumors become adenocarcinoma, which further develop to metastase in lungs, limphoid tissue, and liver (Hughes and Dobson, 2012). This kind of tumor is primarily influenced by age, nutrition status, inbreeding behavior. obesity, lack of vaccination, and administration of certain medicine. Polton (2009), reported other factors such as genetic, level of hormon in blood, virus infection, UV light, carcinogenic subtances, and environment that contribute to triggering this disease.

In cats, mammary gland tumor is more aggressive than in dogs, it is 80% to 90% likely to be malignant, with the majority of these tumors being adenocarcinomas. The cells are more related to progesteron receptor and if cats are treated with progestational drugs, the cells will become mammary carcinoma. The size of tumor ditermines the prognosis status; the smaller size of tumor, the longer free intervals and survival times (Ehrhart, 2008; Morris, 2013).

Yulestari *et al.* (2014) reported the malignancy level of histopathological lesions in canine mammary gland tumor in Bali. they examined 22 histophatological samples of canine mammary gland tumor. However, the reporting case of mammary tumor in cat is very limited in Indonesia. On march 2017, the animal hospital of Syiah Kuala University in Banda Aceh, alleged a case of gland mammary tumor suspect in a thirteen month old female cat that has been given birth. In Syiah Kuala Animal Hospital (SKAH), the rise of this neoplastic disease requires continuous establisment from oncology department. This report is aimed at translating field case into relevant scientific information that may be used as a basis for experimental studies (Salas *et al.* 2015).

Results and Discussion

A one year old female persian cat was examined at Syiah Kuala University Animal Hospital in March 2017. The cat was brought to hospital with mammary gland tumor Haemathology analysis was caried out to discover the cat health condition.

Signalement and medical history of were evaluated. Physical the cat examination was performed, supported by laboratory test including complete blood Regional lymphonodus count (CBC). ultrasonography palpation and was conducted on abdomen area. In order to remove tumor, mastectomy procedure was applied. Before surgery, the cat was given atrophine sulfat as pre medication with dosage 0.04 mg/kg (bw) subcutan.

Enlarged nodules were found on dexter side of mammary gland. There was anatomy and pathological changes on both caudal side. Therefore, the cat was diagnosed with mammary gland tumor, and mastectomy was necessary to remove tumor tissue. Haemathology analysis was caried out to discover the cat health condition. The result was provided in Table.

Parameter	Result	Normal	Description
		value	-
WBC	17,0 x	5,5-19,5 x	Normal
	109 /L	109 /L	
RBC	7,13 X	6-10 x	Normal
	1012/L	1012/L	
HB	9,8 g/	9,5−15 g/	Normal
	dL	dL	
Hematocrite	32,7 %	29 - 45 %	Normal
MCV	45,9 FL	41,0-54	Normal
		FL	
MCH	13,7 pg	13,3 –	Normal
		17,5 pg	
MCHC	29,9	31 - 36	Normal
	g/dL	g/dL	
Platelet	622 x	230 - 680	Normal
	103/ µL	X 103/µL	
Lymphosit %	27,9 %	20 - 55 %	Normal

Before surgery, the cat was given atrophine sulfat as pre medication with dosage 0.04 mg/kg (bw) subcutan. After 10 minutes anesthesi (zoletile) was administered intramuscular with dosage 10-15 mg/kg (bw). During anesthesi stadium, heart rate and respiration was monitored every 5 minutes. The tumor image is presented in figure 1.

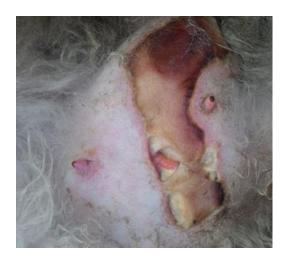

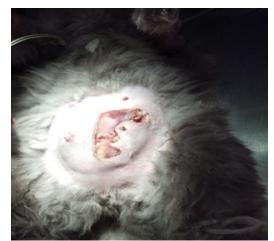

Figure 1. Mammary gland tumor in feline

Incision was conducted on caudal side of mammary gland, blood vessel was ligated using bipolar cautter. The area around the tumor was cleaned from lipid tissue and tumor was removed by using forceps and metzembaum scissor. The tumor size was 7x5x4 cm with solid appearance. Combination of penicilline and streptomycine was sprayed around the incision area and the wound was sutured using chromic catgut size 2/0 metric by subcuticular. Simple interupted stitching was used to tight up the wound using silk 2/0 metric. On the outside of the wound iodine tincture 3% and gentamycine 0.1% were rubbed to minimize secondary infection. The surgery process is provided in figure 2.

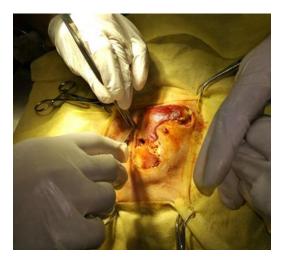

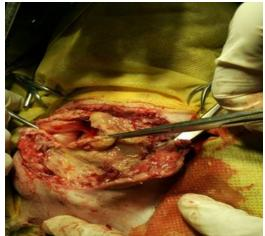

Figure 2. the removal process of mammary gland tumor in feline

After surgery, elizabeth collar was covered to avoid scratching and biting. Medication namely meloxicam, clindamycine, vitamine C and calnex were prescribed. Three days post surgery the wound has not dried completely and still swollen. Five days later, the wound was dried and recovered beautifully. The scar was almost dim entirely (Figure 3).

Seixas *et al.* (2011), Munson and Moresco (2007), Misdorp (2002), and Mayr *et al.* (1990) stated that mammary tumor in cat has several causal agents, and the most common is tubulopapillary carcinoma. The incidence of this disease increased with age and most cases occur in animals over 8 years old, as in other malignant mammary gland tumors. Mammary gland carcinoma in cats tends to be aggressive and locally invasive, and in many occasions metastasizes to other organs (Avci and Toplu, 2012). In this case, further observation should be conducted to find out whether the tumor was metastasized to other tissues.

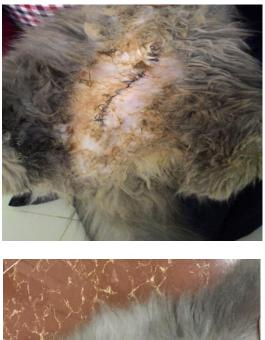

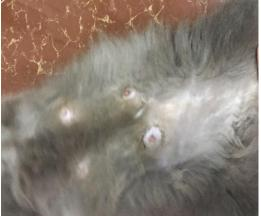

Figure 3. the recovery process after surgery

In recent years, the case of mammal or other tissue sarcomas and/or carcinomas in cats and dogs is increased significantly. probably associated with exogenous and endogenous factors such as age. environmental pollutions, viruses, helminths and other carcinogenic substances (Misdorp Munson and Moresco 2002. 2007). However, in this case, the cause of the tumor was unknown, probably related to environmental pollutions.

References

Avci, H., and Toplu, N. (2012). Tetrathyridiosis and tubulopapillary carcinoma occurring simultaneously in the mammary gland of a cat. *Reproduction in domestic animals*, 47: e36-e38.

- Ehrhart, N. 2008. Mammary Gland Tumors: Your Questions Answered. Proceeding of the NAVC North American Veterinary Conference Jan. 19-23, 2008, Orlando, Florida: 874-876.
- Hughes K and JM Dobson (2012). Prognostic histopathological and molecular markers in feline mammary neoplasia. *Vet J*, 194: 19-26.
- Mayr, B., Schleger, W., Kalat, M., Schweiger, P., Reifinger, M., and Eisenmenger, E. (1990). Cytogenetic studies in a canine mammary tumor. *Cancer genetics and cytogenetics*, 47: 83-87.
- Misdorp, W. (2002). Tumors of the mammary gland. *Tumors in domestic animals*: 575-606.
- Morris, J., 2013. Mammary tumours in the cat: size matters, so early intervention saves lives. *Journal of feline medicine and surgery*, 15: 391-400.
- Munson, L., and Moresco, A. (2007). Comparative pathology of mammary gland cancers in domestic and wild animals. *Breast disease*, 28: 7-21.
- Polton, G., 2009. Mammary tumours in dogs. Irish Vet J, 62: 50-56.
- Salas, Y., Márquez, A., Diaz, D. and Romero, L., 2015. Epidemiological study of mammary tumors in female dogs diagnosed during the period 2002-2012: a growing animal health problem. *PloS one*, *10*: p.e0127381.
- Seixas, F., Palmeira, C., Pires, M. A., Bento, M. J., Lopes, C. (2011). Grade is an independent prognostic factor for feline mammary carcinomas: a clinicopathological and survival analysis. *The Veterinary Journal*, 187: 65-71.
- Soedjono, G., Priosoeryanto, B.P., Wientarsih, I. and Sumarny, R., 2009. Pengobatan penyakit tumor mammae melalaui operasi (matektomi dan ovariohisterektomi) dan kombinasinya (tanaman herbal) pada hewan. *Jurnal Ilmu Pertanian Indonesia*, *14*: 6-14.
- Yulestari, P.O., Berata, I.K. and Supartika, I., Studi Histopatologi Tumor Kelenjar Mammae pada Anjing Di Denpasar

Berdasarkan Umur dan Ras. Indonesia Medicus Veterinus, 3(3).